

FIG. 1



2/17

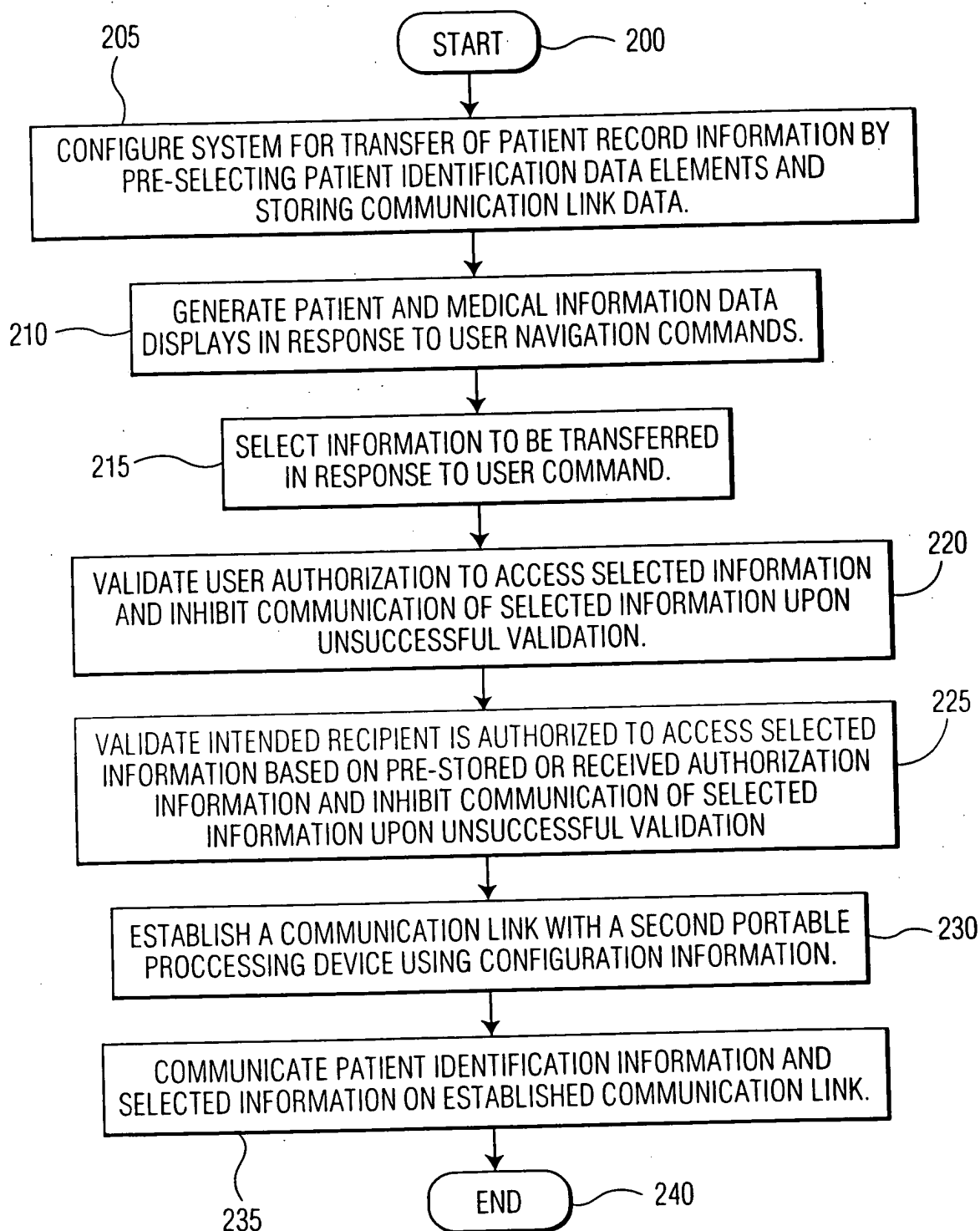

FIG. 2



3/17

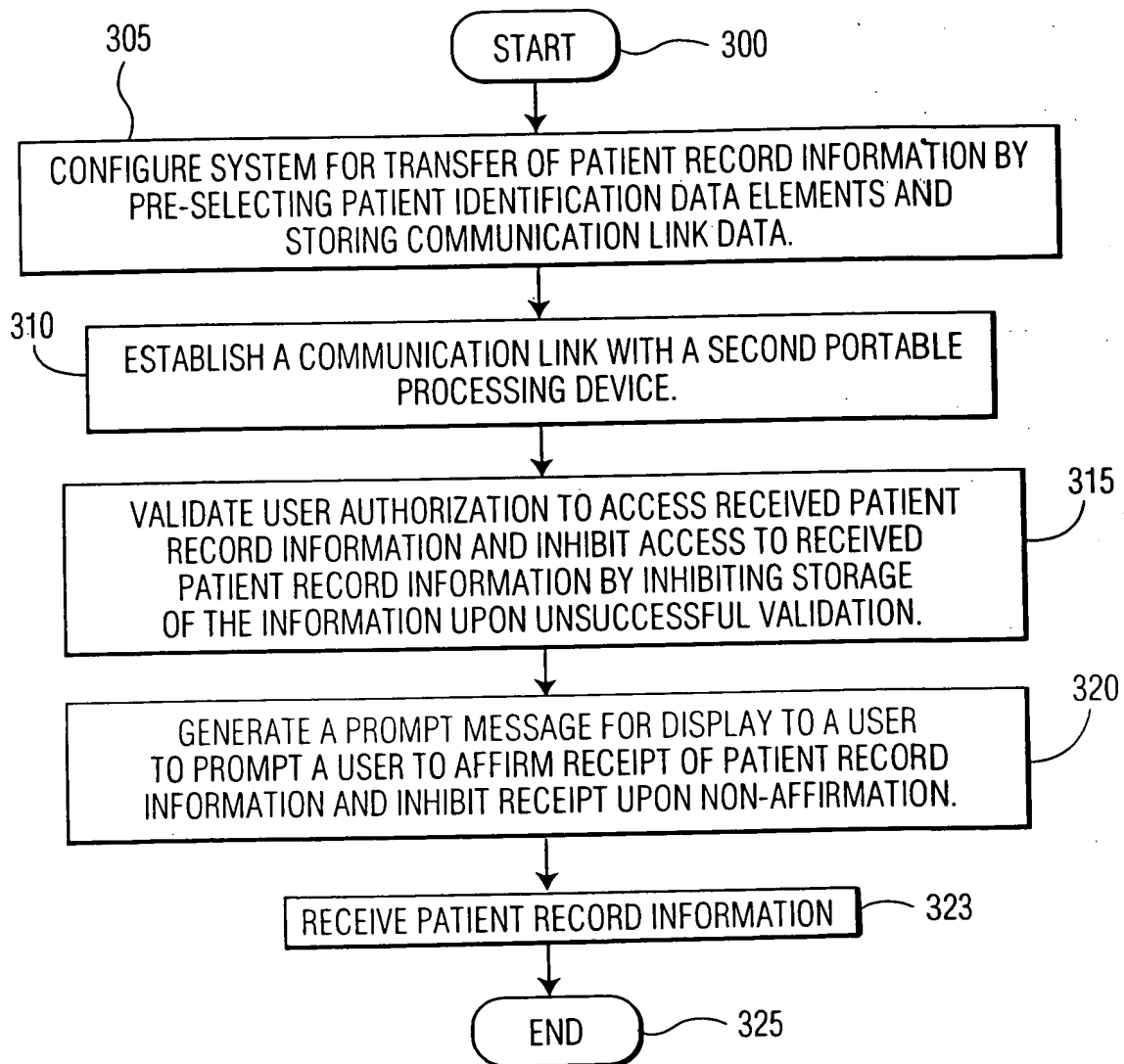

FIG. 3



4/17

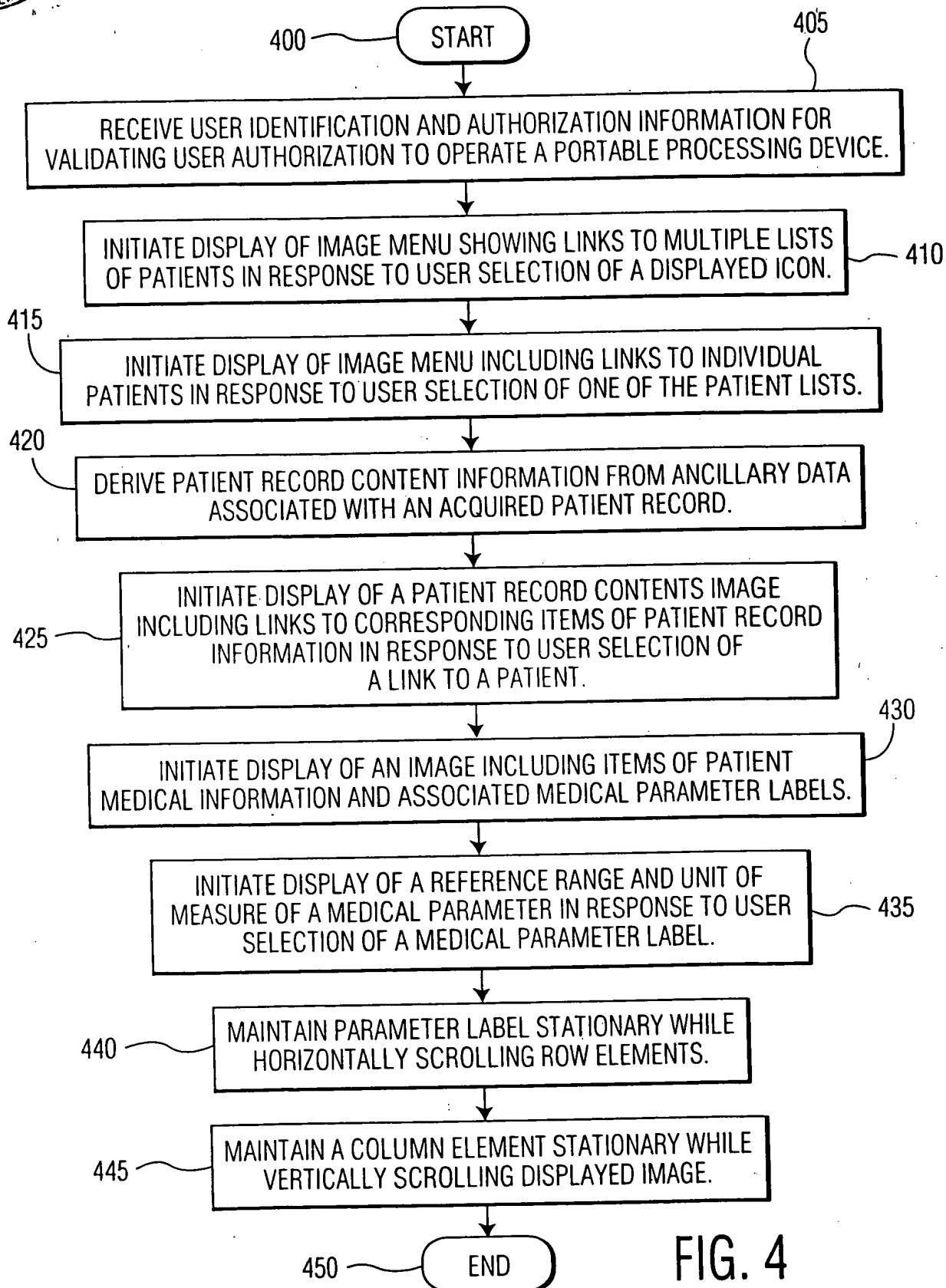

FIG. 4



5/17

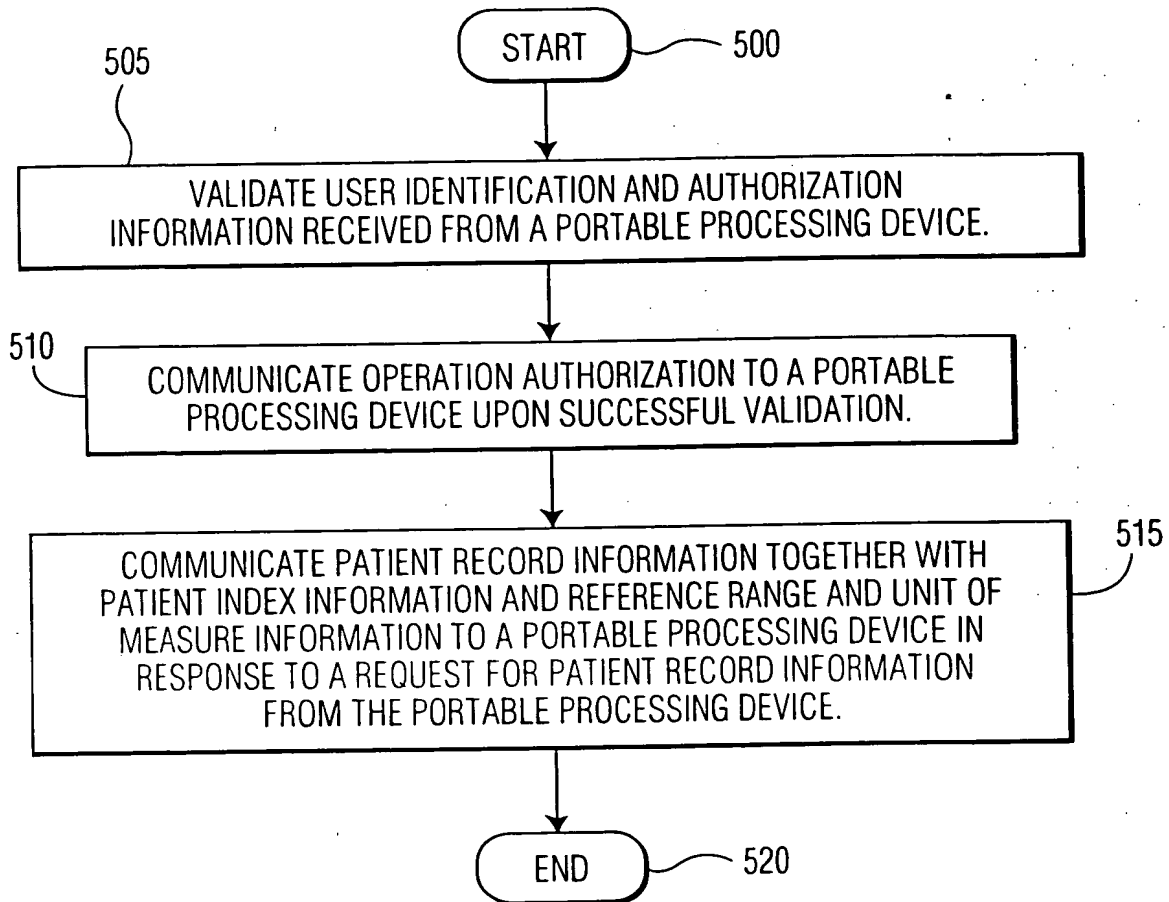

FIG. 5

6/17

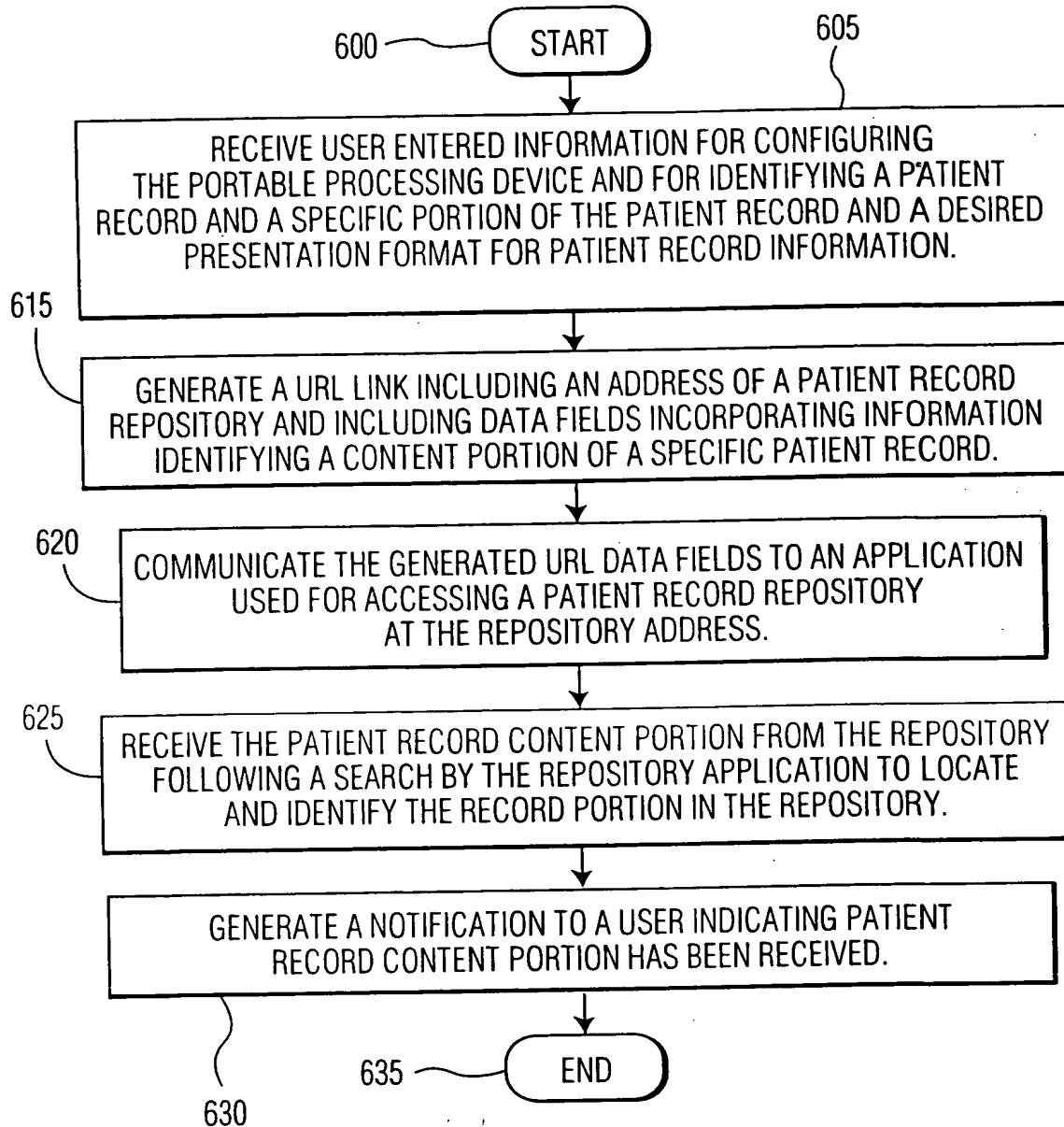

FIG. 6

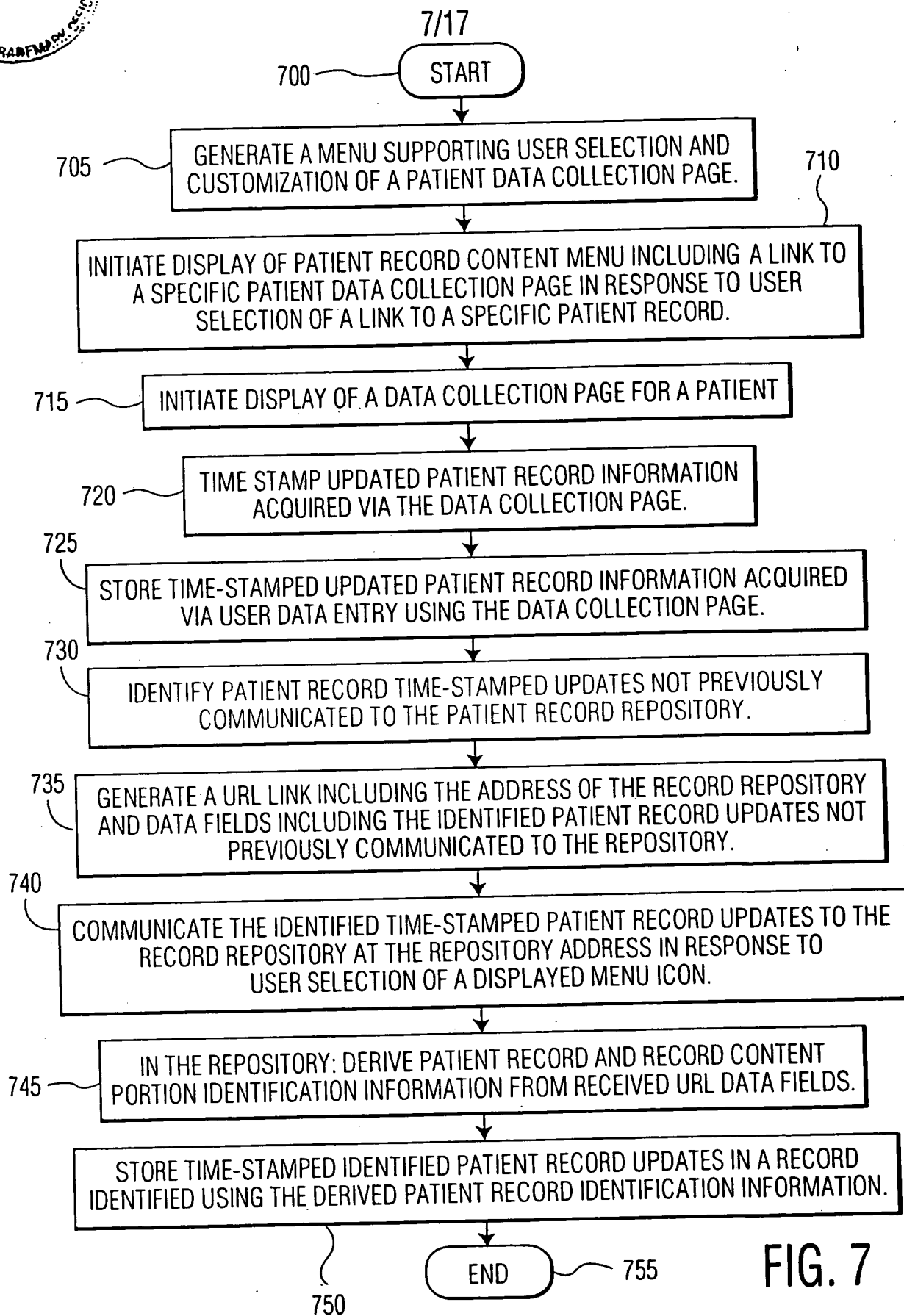

FIG. 7

8/17

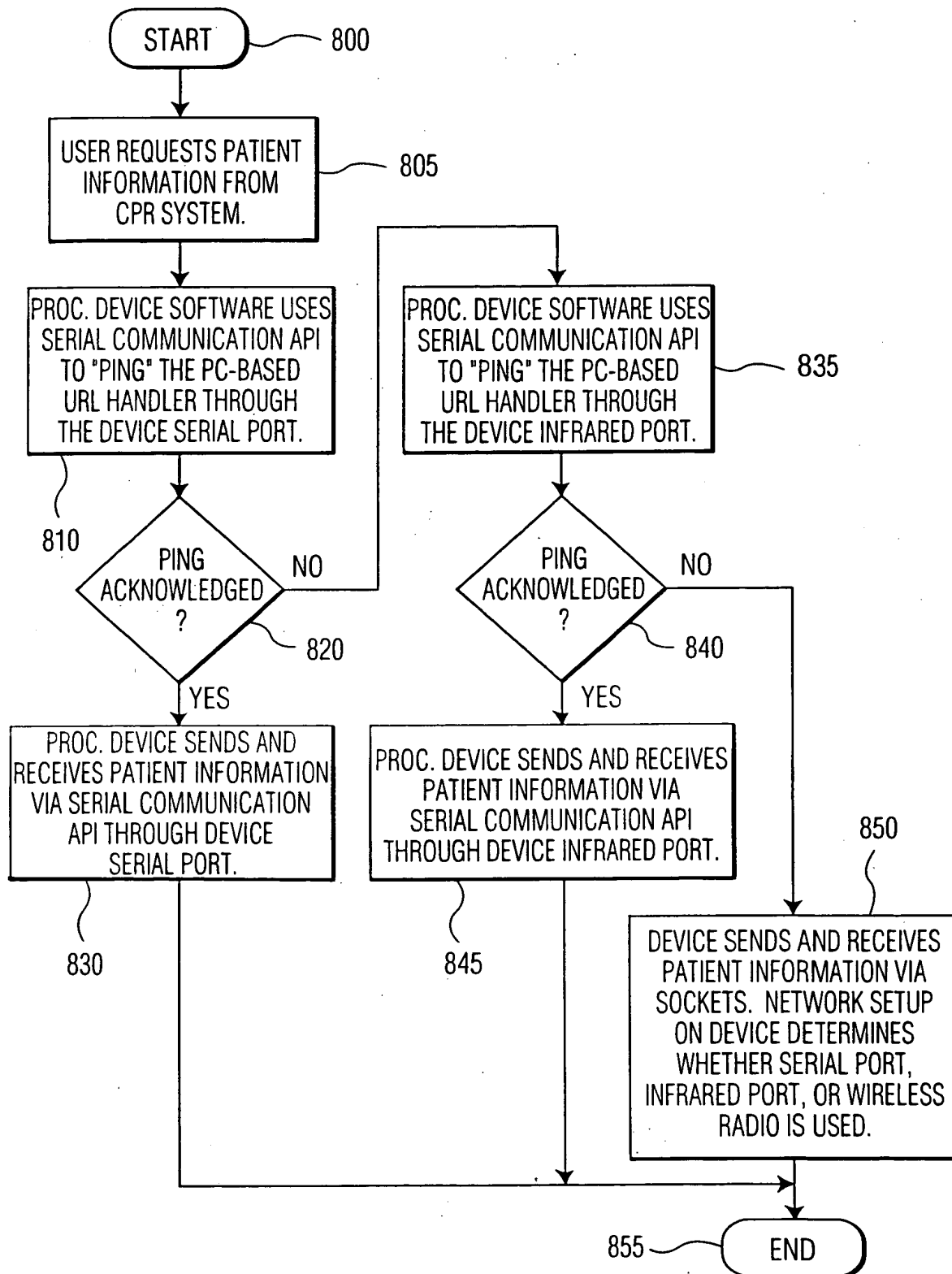

FIG. 8B



9/17

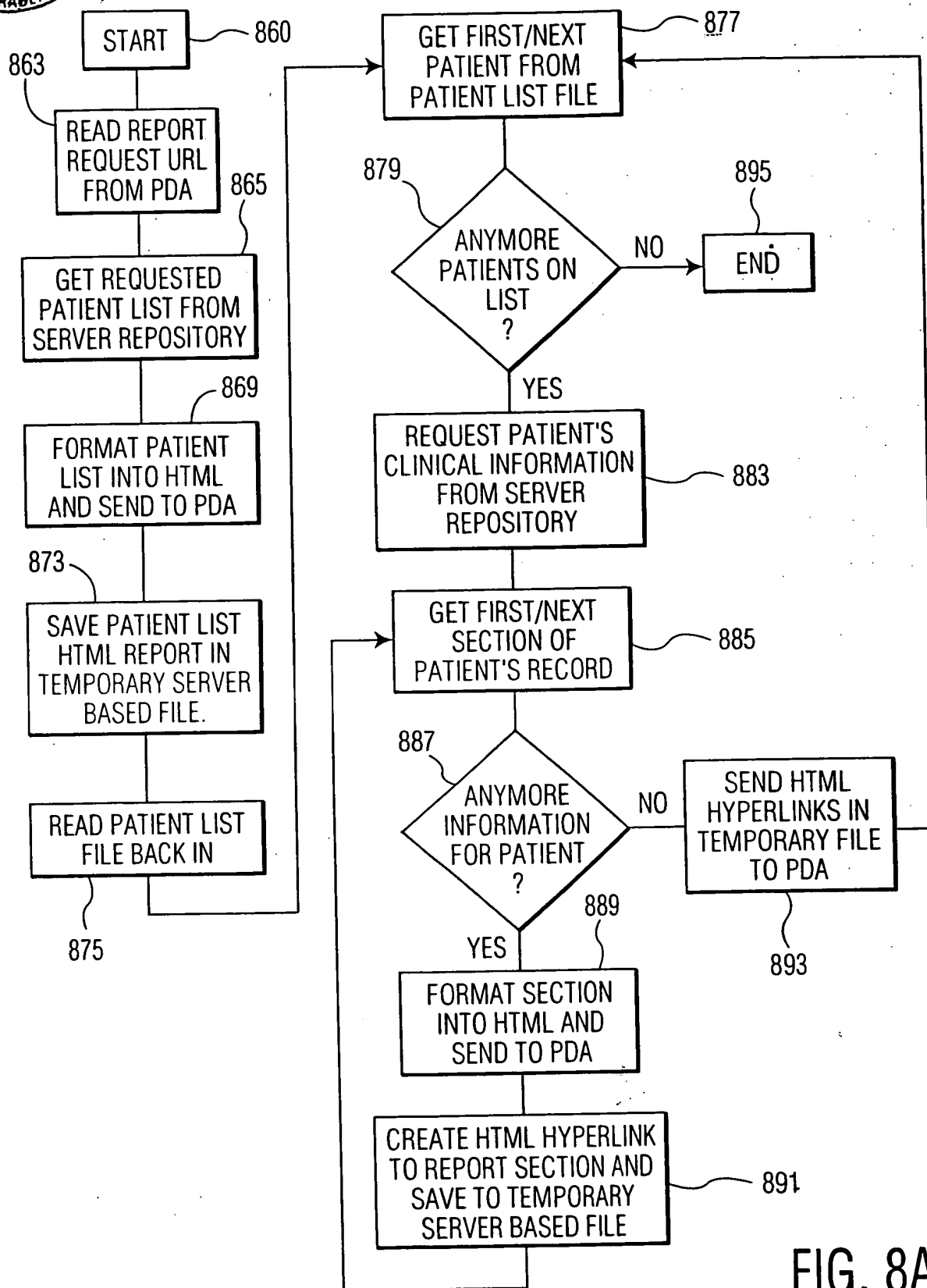

FIG. 8A



10/17

REPORTS

NAME	DATE/TIME
P CP CENSUS-000190	26 SEP 00 06:45
UNIT CENSUS-250U	26 SEP 00 13:00
OFFICE-26 SEP	26 SEP 00 07:15

900 — P CP CENSUS-000190  
903 — UNIT CENSUS-250U  
906 — OFFICE-26 SEP

Navigation icons: back, forward, Rx, copy, paste, delete, search, and a large empty rectangular area.

FIG. 9

IP CP CENSUS 000190

NAME	NS	RM/B
BLOOM, VALERIE S	A/BC	A/BC02
BURCH, THOMAS	CA54	CS010B
DIXON, OTIS M	NOV1	NV104B
FERSKY, ELVIS J	NOV2	NV201A
GRECO, CLARK G	NURS	010504
INGRAM, MARTHA S	NURS	010803
KAPLAN, ELVIS A	2CCU	020401
NOBLE, ORLIN K	2EST	020501
PARSON, CLEMENTINA	3SOU	031002
RANDALL, VANESSA	3SOU	031203
JACKSON, OSIO	3WST	031301

908 — BLOOM, VALERIE S  
909 — BURCH, THOMAS

Navigation icons: back, forward, Rx, copy, paste, delete, search, and a large empty rectangular area.

FIG. 10



11/17

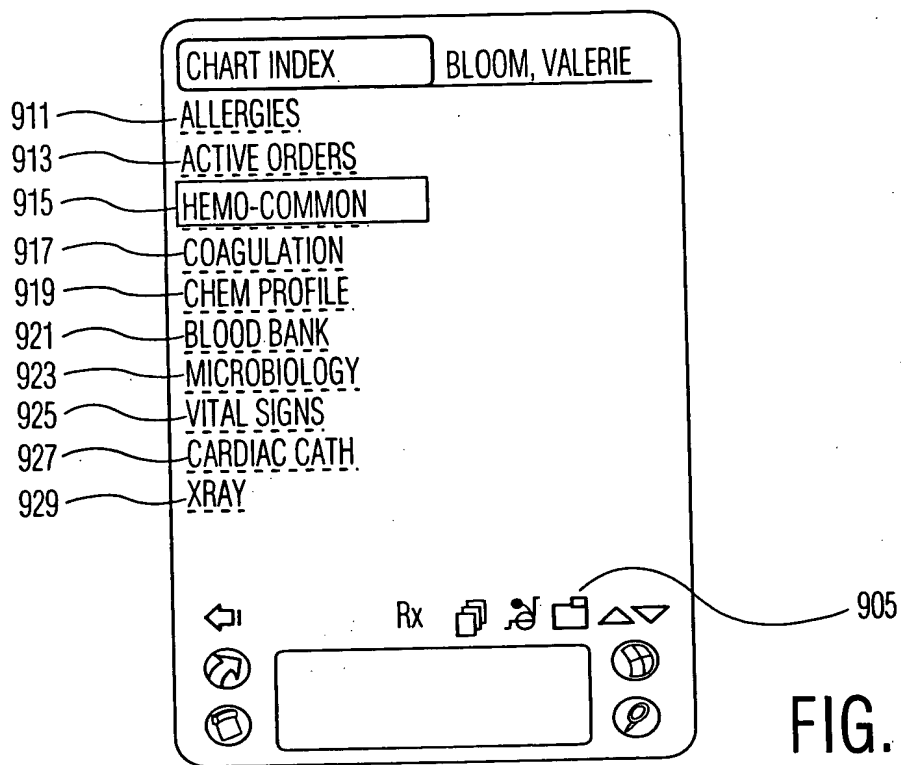

FIG. 11

930

	10 FEB 00 06:00	09 FEB 00 06:24
WBC	8.8	8.3
RBC	4.37L	4.43L
HGB	13.1L	13.4L
HCT	38.7L	39.8L
MCV	88.5	89.7
MCH	30.1	30.3
MCHC	34.8	33.8
RDW	12.4	12.6
PLATELETS	166	160
MPV	9.4	9.0

FIG. 12



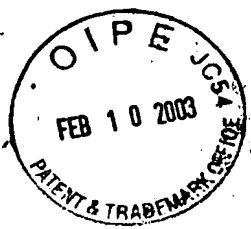

12/17

933 CT SCANS PARSON, CLEME  
06 APR 95 CT CHEST W/IV CONTRAST  
14:18  
28 MAR 95 CT MAXI-FACIAL W/O IV  
12:18 CONTRAST  
935 NUCLEAR MEDICINE  
06 APR 95 LUNG PERFUSION SCAN  
14:59  
937 SPECIAL PROCEDURES  
27 MAR 00 PERCUT PLACEMENT OF GASTRO  
TUBE  
27 MAR 00 PERCUT PLACEMENT OF GASTRO  
TUBE  
Rx [icon] [icon] [icon] [icon] [icon]  
[icon] [icon] [icon] [icon]

FIG. 13

939 TEXT REPORT PARSON, CLEME  
CT CHEST W/IV CONTRAST  
APR 06, 1995 14:18  
HIGH RESOLUTION CT OF THE CHEST WITH  
INTRAVENOUS CONTRAST 06 APR 95 1357  
HOURS WITHOUT COMPARISON: HISTORY:  
CYSTIC FIBROSIS: PREOPERATIVE  
EVALUATION FOR LUNG TRANSPLANT THE  
COMPARISON FILMS ARE NOT AVAILABLE AT  
THIS TIME, FINDINGS: 1. THERE IS  
EXTENSIVE SACULAR BRONCHIECTASIS SEEN  
THROUGHOUT BOTH LUNGS, PREDOMINANTLY  
IN THE CENTRAL REGIONS AND UPPER LOBES.  
Rx [icon] [icon] [icon] [icon] [icon]  
[icon] [icon] [icon] [icon]

FIG. 14



13/17

HEME SURVEY BURCH, THOMAS

01 JUL 99 15 SEP 95  
06:46

941

WBC	22.0	8.0
RBC		3.90
HGB		13.0
HCT		34.0
MCV(MCV)		89.0
MCHC(MCHC)		33.0
RBC DIST WIDTH (		14.1
PLATELET (PLTT)		
REL WBC DIFF (%)		

14Sep95 08 Sep 95

943

Navigation icons: back, forward, Rx, copy, paste, delete, print, search, and a large empty rectangular box.

FIG. 15

951

REF RANGES BURCH, THOMAS

WBC 3.5-8.5 K/UL  
RBC 3.80-5.00 M/UL  
HGB 11.8-15.4 G/DL  
HCT 35.0-45.0 ML/DL  
MCV(MCV) FL/RBC  
MCHC(MCHC) 33.0-37.0 G/DL RBC  
RBC DIST WIDTH (RDW) 12.0-15.0  
PLATELET (PLTT) 170-380 K/UL  
%TOT.NEUT (TNEUT) % WBC  
%SEGS (SEGS) % WBC  
%BANDS (BAND) % WBC  
%LYMPHS (LYMP) % WBC

Navigation icons: back, forward, Rx, copy, paste, delete, print, search, and a large empty rectangular box.

FIG. 16



14/17

961

EDIT	GET REPORT	OPTIONS
NAM	LAST SCHEDULED	✓S
BLOC	UP-TO-THE-MINUTE	✓U
BURC	HOSPITAL-GENERATED	✓H
DIXO	REFRESH PATIENT...	✓P
FERS	MENU HELP	
GRECO, CLARK G      NURS      010504		
INGRAM, MARTHA S      NURS      010803		
KAPLAN, ELVIS A      2CCU      020401		
NOBLE, ORLIN K      2EST      020501		
PARSON, CLEMENTINA      3SOU      031002		
RANDALL, VANESSA      3SOU      031203		
JACKSON, OSIO      3WST      031301		
<div>⏪ ⏩ Rx 📄 🗑️ 📁 ⚙️</div> <div>🔄 [ ] 🔍</div>		

FIG. 17A

IP CP CENSUS	000190	▶
NAME	NS	RM/B
BLOOM, VALERIE S	A/BC	A/BC02
BURCH, THOMAS	CAS4	CS010B
DIXON, OTIS M	NOV1	NV104B
FERSKY, ELVIS J	NOV2	NV201A
GRECO, CLARK G	NURS	010504
INGRAM, MARTHA S	NURS	010803
KAPLAN, ELVIS A	2CCU	020401
NOBLE, ORLIN K	2EST	020501
PARSON, CLEMENTINA	3SOU	031002
RANDALL, VANESSA	3SOU	031203
JACKSON, OSIO	3WST	031301
<div>⏪ Rx 📄 🗑️ 📁 ⚙️</div> <div>🔄 [ ] 🔍</div>		

FIG. 17B



15/17

ROW HEADERS  
LOCK WHEN  
SCROLLING  
LEFT/RIGHT  
970

CLOUMN HEADERS  
LOCK WHEN  
SCROLLING  
UP/DOWN  
973

HEME SURVEY		BURCH, THOMAS		▶	
		01 JUL 99	15 SEP 95		
			06:46		
WBC	22.0		8.0		
RBC			3.90		
HGB			13.0		
HCT			34.0		
MCV(MCV)			89.0		
MCHC(MCHC)			33.0		
RBC DIST WIDTH (			14.1		
PLATELET (PLTT)					
REL WBC DIFF (%)					
14 SEP 95 08 SEP 95					
◀▶ Rx [icon] [icon] [icon] [icon] [icon]					
[icon] [icon] [icon] [icon]					

FIG. 18



16/17

EDIT GET REPORT OPTIONS

N	DELETE REPORT	/TIME
B	BEAM NEXT SELECTION	01 16:02
990	BEAM CURRENT PAGE	00 07:04
991	COPY NEXT SELECTION	01 15:31
992	COPY CURRENT PAGE	
	CANCEL	
	EDIT MENU HELP	

Rx [Navigation Icons]

FIG. 19

APPLICATION LINK

HELP

APPLICATION	BUTTON	SEND
PROGRAM NAME	TEXT	PAT?
MEDWRITER	IRX	<input checked="" type="checkbox"/>
		<input type="checkbox"/>
		<input type="checkbox"/>

SAVE CANCEL

NOTE: EXIT AND RESTART THE APPLICATION FOR THESE PREFERENCES TO TAKE EFFECT.

Rx [Navigation Icons]


BUTTON DEFINITION  
IN APPLICATION  
SETUP...

FIG. 20A





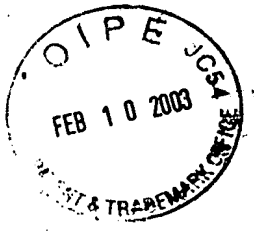

17/17

ROUNDSTRACKER BLOOM, VALERIE 

BED: 327 AGE: 55 SEX: F DOB: 01

ADM: 14 MAR 01 MR: 123456789

DIAGNOSES:

▼ -- SELECT DIAGNOSIS --

▼ -- SELECT DIAGNOSIS --

▼ -- SELECT DIAGNOSIS --








▼ -- SELECT DIAGNOSIS --

[ ]

CODE STATUS:

▼ -- SELECT STATUS --

[ ]






    

FIG. 20B